



ANNUAL CONFERENCE OF  
THE INDIAN ASSOCIATION OF  
CLINICAL MEDICINE

**IACMCON**  
2025-GMCH, CHANDIGARH



14<sup>th</sup>-16<sup>th</sup> November, 2025

GMCH, Sec-32, Chandigarh, India

## Poster Presentations

### Guidelines for posters

- Posters will be in physical format
- Boards will be provided.
- Please carry your scissors, tape, thumb pins.
- Poster numbers will be displayed on the boards.
- Please place your posters in time.
- Please remove your posters in time.
- The organizers will not be responsible for misplaced/lost posters.

### Orientation: PORTRAIT

Width 2 feet 9 inches

Height 3 feet 9 inches



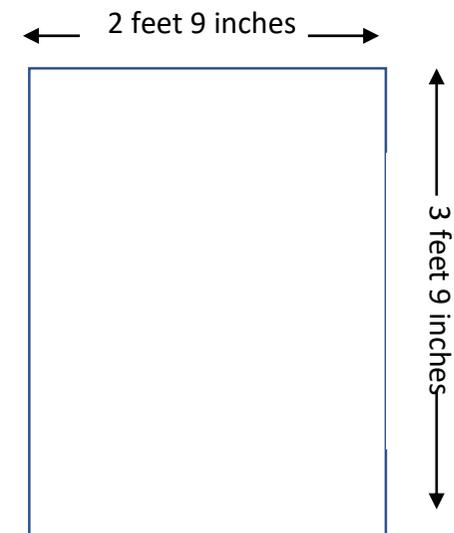

## Day-1 | Friday Nov 14 2025 | 2:00 pm to 3:30 pm

Venue: Exam Hall Level 7

Session POS-1 & POS-2: 2:00 pm to 3:30 pm.

Poster numbers P1 to P-56B

POS-1	2:00 pm-3:30 pm	Excel no.	Submission no.	Name	Topic
P1		1	219192	Varsha Luthra	Acute interstitial nephritis coexisting with rhabdomyolysis
P2		6	181697	P Suraj Naik	Rare Presentation of Cisplatin-Induced Thrombotic Microangiopathy with Coexisting Immune Complex MPGN in a Patient with Head and Neck Cancer
P3		8	835265	Anshika Chugh	Acute Haemolysis Following Naphthalene Ingestion in a G6PD-Deficient Patient
P4		11	417104	Bharti	The Rare Fibrotic Face of Myeloma: IgD Lambda Subtype with Grade 3 Marrow Fibrosis
P5		12	638139	Bharti	Biliary Ascariasis with Concurrent Hepatitis A Infection: A Diagnostic and Therapeutic Challenge
P6		13	196386	Aayush Bishnoi	A Rare Case of Concurrent Amyloid Nephropathy and Lupus Nephritis in a Patient with Systemic Lupus Erythematosus
P7		14	635448	Aayush Bishnoi	An Unusual Coexistence of Probable Huntingtons Disease and Pulmonary Sarcoidosis: Diagnostic Intersection of Neurodegeneration and Granulomatous Disease
P8		15	964509	Aayush Bishnoi	Cystic Artery Pseudoaneurysm Presenting with Hemobilia and Pancreatitis in a Patient with Calculous Cholecystitis
P9		38	677248	Antra Singhal	Giant fecaloma in a 32 year old female

P10		39	941788	Neha Choudhary	Apml masquerading as miscarriage: Atypical presentation of APML
P11		41	235123	Anshika Chugh	Reversible Calf Pseudohypertrophy in an Adult Male: A Case of Hoffman Syndrome
P12		49	945818	Disha Gupta	Beyond Alveolitis: Recognising Spontaneous Pneumothorax in Paraquat Poisoning
P13		60	114737	Praveen Kumar Sahu	Alezzandrini Syndrome: A Rare Case with Unusual Association
P14		62	479272	Vinod Kumar	Primary Pachydermoperiostosis (Touraine“ Solente“ GolÃ© Syndrome) in a Young Male.
P15		79	641218	Pushpendu Chandra	PARANEOPLASTIC ACRAL VASCULAR SYNDROME IN CASE OF METASTATIC ESOPHAGEAL MALIGNANCY
P16		81	181386	Mehar Aggarwal	A Fine Line Between Benign and Autoimmune: The Kikuchi Fujimoto-Lupus Diagnostic Trap
P17		86	445316	Shubhi Gupta	The Double Hit :A Rare Presentation of Granulomatosis with Polyangiitis presenting as Sensorineural Hearing Loss in a patient of Primary Sjogrens Syndrome
P18		87	532175	Ambadas Rathod	From Toxin to Tension Pneumothorax: An Unusual Case of Daisley Barton Syndrome
P19		88	823767	Abhinav Gupta	Refractory Variceal Bleed Managed with TIPS: A Case Report
P20		103	865135	Mandeep Singh	A Rare Case of Symptomatic Sickle cell trait with Beta -Thalassemia trait Presenting with Severe Anaemia in Young male
P21		104	833136	Subodh Jibhakate	Posterior Reversible Encephalopathy Syndrome

P22		105	717765	Kartik verma	A Rare Case of Ulcerative Colitis Associated with Pyoderma Gangrenosum and Primary Sclerosing Cholangitis in a Middle-Aged Male
P23		112	910530	Hrishabh Singh	Paradox of thyrotoxicosis
P24		115	728338	Muskan gupta	œNarrow escape: Adult-Onset Aqueductal Stenosis
P25		116	600378	Kartik verma	A Rare Case of Leptospirosis Presenting in the Form of Myositis. A Case Presentation
P26		120	563011	Nargis Banoo	Uveomeningeal Syndrome:A diagnostic dilemma between tuberculosis and sarcoidosis
P27		121	964758	Piyush Mittal	Wilkie syndrome secondary to disseminated koch's - A rare case report
P28		125	205955	Aashish Chaudhary	A Case of Familial Neurofibromatosis type 1
P28 A		?	1020	Dr Garima Monga	Unveiling a Rare Diagnosis Van Der Knaap Leukodystrophy in an Adult Male
P28 B		?	1036	Dr Shubham Garg	Bilateral Watershed Infarcts Secondary to Opioid Toxicity-Induced Hypoperfusion

<b>POS-2</b>	<b>2:00 pm- 3:30 pm</b>	Excel no.	Submission no.	Name	Topic
P29		130	592223	Mitali Aggarwal	Pyomyositis in newly diagnosed type 2 DM
P30		136	556148	Dr Mohini Asija	Association of chronic atrophic gastritis in autoimmune thyroiditis
P31		141	972195	Sachit Khurana	The Prognostic Role of Thrombocytopenia in Staphylococcus aureus Infective Endocarditis: A Case Report
P32		149	641919	Mohit Mangla	Rapid improvement in acute on chronic liver failure (ACLF) induced by Hepatitis B flare with Tenofovir therapy
P33		153	814377	Peush Garg	Radiology vs Serology: A Case of Multiple Intracavitary Aspergillomas with Negative Mycology in an Immunocompromised Host
P34		154	722710	Navdeep Kaur	Hemotoxic snakebite leading to post circulation infarct
P35		155	580594	Dr. Karan Singh	The Hemolytic Masquerade of Typhoid Fever
P36		156	967332	Mayank Bansal	POSTER-LATE ONSET ANTISYNTHEASE SYNDROME-A RARE CASE REPORT FROM INDIA
P37		159	289306	Somya Chauhan	Reversible Cerebellar Toxicity Due to Prolonged Metronidazole Use: A Case Report
P38		163	899330	Ganisetti Divya	Metronidazole Induced Pan-cerebellar Syndrome with Peripheral Neuropathy: A Rare but Reversible Neurotoxicity
P39		164	517842	Shaveta	Macrophage Activation Syndrome in Abdominal Tuberculosis: An emerging facet of TB-Associated HLH
P40		166	986209	Andru Krishna Vamsi	Chronic Thromboembolic Pulmonary Hypertension (CTEPH) : a case report
P41		167	787391	Dr Mohini Asija	Association of Chronic Atrophic Gastritis in Autoimmune thyroiditis patient
P42		169	287751	Dr Janvhi	EVANS SYNDROME MASQUERADING AS MEGALOBlastic ANEMIA
P43		175	122082	Mayank Bansal	Late-Onset Anti-Synthetase Syndrome:A Rare case report from India
P44		179	274170	Abhishek Dahiya	Echinococcus complicating Hemophagocytic Lymphohistiocytosis associated rhabdomyolysis: a case report.

P45		183	515766	pratibha sindhu	from mutation to manifestation: clinical spectrum of hereditary pancreatitis
P46		190	356244	Markendey Khanna	DISSEMINATED TUBERCULOSIS WITH HEPATIC INVOLVEMENT PRESENTING AS DECOMPENSATED CHRONIC LIVER DISEASE
P47		20	926593	Pushpendu Chandra	Case Report Hirayama Disease
P48		196	779950	Dr Ark Goyal	Tenofovir induced renal tubular acidosis leading to refractory hypokalemia
P49		?	?	Ankush Kaushik	IDIOPATHIC HYPOPITUITARISM PRESENTING AS PROPORTIONATE SHORT STATURE WITH DELAYED PUBERTY
P50		18	151593	Marpadaga saideep reddy	Ischemic stroke in Multiple honey bee sting bites
P51		31	400324	Dr Saveen Kadian	A Missing Lobe, A Blocked Vein: Successful DOAC Therapy for Rare Congenital Hepatic Anomaly
P52		36	553153	Dr. Hardik Sakariya	Euglycemic DKA in the Setting of SGLT2 Inhibitor Use: A Rare but Preventable Complication
P53		42	551395	Dr Shikhar Tewatia	A case of Hypothyroidism induced psychosis landing up in Myxoedema coma
P54		43	138121	Rinish Patel	JUVENILE IDIOPATHIC ARTHRITIS: A CASE REPORT
P55		45	911581	Singh Archana Anilkumar	Pleural Secondaries From Spindle Cell Sarcoma-A Case Report
P56		58	558302	Himanshu Saini	Intracranial Tuberculoma Causing Midline Shift in a Case of Tuberculous Meningitis: A Neuroimaging Perspective
P 56 A		4	893953	Navidh Ifthikar	Primary CNS Vasculitis : Insights from a case series
P 56 B		?	Reg no. 1196	N.kalaiarasan	Floaters That Revealed More Than Vision, PSG IMSR , Coimbatore

## Day-2 | Saturday Nov 15 2025 | 2:00 pm to 3:30 pm

Venue: Exam Hall Level 7

Session POS-3 & POS-4: 2:00 pm to 3:30 pm.

Poster numbers P57 to P116

POS-3	2:00 pm-3:30 pm	Excel no.	Submission no.	Name	Topic
P57		4	893953	Navidh Ifthikar	A Clinical Overview of Amyloidosis Across Organ Systems
P58		5	966952	Dr. Ramneek Kaur bindra	From Platelets to Proteinuria – Essential thrombocytosis driving Renal amyloidosis and Chronic kidney disease
P59		10	181834	Ashutosh kumar joshi	When Hiccups herald a demyelinating disorder:A case of Neuromyelitis optica.
P60		16	506665	Dr Thejasetuo Tseikha	Importance of early recognition of Neuromyelitis Optica in patients with Optic Neuritis (recurrent).
P61		17	564624	Dr.V.L.Hmangaihzei	Gastrointestinal manifestations of IgA Vasculitis
P62		9	281409	Subhodip Dewan	Accentuated coagulation and cortical clots
P63		19	516050	Tanmoyee Samanta	THE GREAT IMITATOR: A RARE DIAGNOSTIC CHALLENGE
P64		21	731498	Rajat Kumar Halder	A Multisystem Mystery: From Swelling to Fibrosis
P65		23	407802	Lalit Kumavat	Infantile-Onset Dystonia with a Novel KMT2B (c.880A>G; p.Met294Val) Variant: Expanding the Genotypic and Phenotypic Spectrum of DYT-KMT2B (Dystonia 28)
P66		24	252327	Siddheswar Debbarma	A Rare Case of Ascites in a Young Woman
P67		25	513677	Arbin Tamang	Takayasu Arteritis in Male Presenting as Hypertrophic Pachymeningitis : A rare case report.

P68		27	887814	Sayantani Bhadury	UNMASKING ANTI-SYNTHEASE SYNDROME: A MULTISYSTEM AUTOIMMUNE ENIGMA
P69		37	793891	Sajahan Molla	Autoimmunity and muscle necrosis: Tracking the trail
P70		40	995923	Lalit Kumavat	Interstitial Pneumonia with Autoimmune Features (IPAF) Presenting with Inflammatory Myopathy and Raynauds Phenomenon.
P71		44	784179	Prasanta Sagar Tripura	Evaluation of Endoscopic findings in patients with upper gastrointestinal bleeding - an observational study
P72		46	103737	Singh Archana Anilkumar	Hemophagocytic Lymphohistiocytosis – A Challenging Hurdle For Physicians
P73		47	429232	Debatosh Basu	Mixed Connective Tissue Disease With Pyoderma Gangrenosum: A Rare Association And Therapeutic Challenge
P74		48	263183	Eshan Chakraborty	Can the Self Paralyze itself? Unmasking a rarity
P75		50	953052	Dr. Debarghya Dey	HYPOKALEMIC PERIODIC PARALYSIS, AN UNUSUAL CLUE TO PRIMARY SJĀ–GREN’S SYNDROME – A CASE REPORT
P76		53	536934	Deep Mazumdar	An overlap beyond an overlap
P77		56	528942	Abhishek Rajashekar Muchandi	An uncommon cause of fever and hemoptysis
P78		57	162963	Pubali Mandal	A Rare Case Of Neuroborreliosis with Myelopathy : Diagnostic and Therapeutic Challenges
P79		63	811392	nischal garg	Dengue Myocarditis Presenting as Inferior Wall ST Segment Elevation MI
P80		64	129431	Topi Sora	A Rare Presentation of Fibrocalculous Pancreatic Diabetes in a Young adult without childhood abdominal pain – A Diagnostic Challenge

P81		65	491416	Kumar B J	A silent hemostatic saboteur behind the bruised diagnostic and therapeutic challenge
P82		66	670817	Gayatri Sunejaja	MICROVASCULAR CROSSTALK: RETINAL AND RENAL INTERPLAY IN DIABETIC PATIENTS
P83		67	143531	Debleena Pal	Hypertensive Urgency In Pregnancy
P84		69	927740	Dr.Shradha Khati	A Case of Autoimmune Convergence
P84A			ID 1309	Dr Pranav Asari	Beyond Tropical Fever: Unmasking HLH in Scrub Typhus
P84B			ID 1310	Dr. Abdul Rahman	Systemic Lupus Erythematosus Presenting as Pyrexia of Unknown Origin and Abdominal Tuberculosis Mimic: A Diagnostic Challenge.
P84C			ID 1311	Dr Hemant Kumar Meena	A Stomach Full of Secrets: Gastric Amyloidosis as the First Clue to Multiple Myeloma

POS-4	2:00 pm- 3:30 pm	Excel no.	Submission no.	Name	Topic
P85		70	464990	Uttam Kumar Halder	When Proteins Betray: An Enigmatic Triad of IgA Lambda Myeloma, Renal AL Amyloidosis, and Chronic HCV
P86		71	410569	Bikashraj Paul	Canvas of skeletal abnormalities on a soft palette
P87		72	658715	Anupam Roy	PANCOAST SYNDROME - A RARE PRESENTATION OF NON HODGKINS LYMPHOMA
P88		73	132897	Ayush Raj	One Lesion, Many Defects
P89		75	591024	Muhammed Hubais N P	PARTIAL SEIZURE WITH IMPAIRED CONSCIOUSNESS DUE TO NON KETOTIC HYPERGLYCEMIA -A case report
P90		77	222395	Angelin Francis.T	Cerebral Malaria Masquerading as CVA
P91		78	540410	Washim Akram Ali	Bleeding and beyond
P92		82	433888	Dr Thejasetuo Tseikha	Recurrent Optic Neuritis and Longitudinally Extensive Myelitis in a Young Female: Why Thinking of Neuromyelitis Optica Early Matters
P93		98	444816	Sourabh Roga	An atypical case of Sturge Weber Syndrome presenting with bilateral facial port wine stains
P94		100	0	Nipun Goel	A Unique Triad of Sjögrens Syndrome with secondary Immune Thrombocytopenic Purpura and Lupus Anticoagulant presenting as Bleeding Diathesis with Rash
P95		101	0	Nipun Goel	Fulminant Anti-NMDA Receptor Encephalitis in a Teratoma-Negative Patient: A Rare and Fatal Primary Presentation
P96		102	582405	Lumsing Gangmei	Intracranial Hemorrhage in Hemotoxic Snakebite

P97		109	861428	Dr. Kommu Karuna Pranami	WHEN PLATELETS GO ROGUE- CASE REPORT ON ESSENTIAL THROMBOCYTOSIS
P98		111	276721	Purnima Margekar	Evans Syndrome: Autoimmune Demolition
P99		113	140616	Indu Chandana A	Inflammatory Arthritis and Interstitial Lung Disease in Sickle Cell Anemia: A Rare Clinical Encounter
P100		118	642094	Seram Rajshree Devi	INTERVENTRICULAR SEPTAL RUPTURE FOLLOWING ANTERIOR WALL MYOCARDIAL INFARCTION THROMBOLYSED WITH STREPTOKINASE INJECTION.
P101		119	205156	Santhosh M	IDIOPATHIC PURE RED CELL APLASIA- A CASE REPORT
P102		124	685828	Priyanka Belur	A MISSED CASE OF INTRACTABLE NAUSEA AND VOMITING
P103		128	446008	Shubham kumar	Unexplained pancytopenia in a healthy teenager
P104		138	537205	Dr Ashish Agarwal	Histoplasmosis
P105		139	382802	Dr Aayushi Kothari	Rare Coexistence of Thyroid Neuroendocrine Tumor and Cerebral Invasion by Trichophyton schoenleinii Mimicking Tuberculous Meningitis
P106		172	466338	Dr. Nurbhaydan Gadhavi	A Diagnostic Challenge: Dermatomyositis with Normal CPK
P107		177	335281	Dr. Michael Vanlalhriata	~Young and Hypertensive “ Secondary Hypertension Masquerading in Takayasu Arteritis
P108		180	434332	Akash Kumar	Every TTP Does Not Present with a Classical Pentad

P109		184	348298	Beena Wadhvani	A RARE CASE OF EOSINOPHILIC GRANULOMATOSIS WITH POLYANGIITIS WITH PALPABLE PURPURA
P110		185	291327	Elizabeth Laltluangzeli Sailo	Lupus Nephritis with an atypical serological profile- ANA negative by ELISA, anti-dsDNA negative, anti-PCNA positive- and Renal Thrombotic Microangiopathy
P111		192	134043	Deepashree	Hoffmanns Syndrome: A Diagnostic Clue to Untreated Hypothyroidism
P112		193	503144	Akash Aggarwal	Catastrophic APLA in a Male Patient
P113			Reg no. 1189	Kartavya Nandwana	Unusual presentation of neurosyphilis-LGBS
P114			Reg No. -1312	Dr. KARMAN JIWANPURI	Digital Gangrene with Palpable Pulses: An Unusual Presentation of Secondary Antiphospholipid Syndrome in Systemic Lupus Erythematosus
P115			Reg. No. - 1319	Dr. Neelaksh Arya	Seronegative Celiac Disease Presenting with Short Stature and Primary Amenorrhea: An Atypical Case Report.
P116			Reg. No. - 1320	Dr. Mridul Goyal	Dermatomyositis sine dermatosis : A diagnostic challenge